Cornea, Conjunctiva, and Scleral Anatomy

Denise Goodwin, O.D., F.A.A.O.

1


Figure 3.3

2

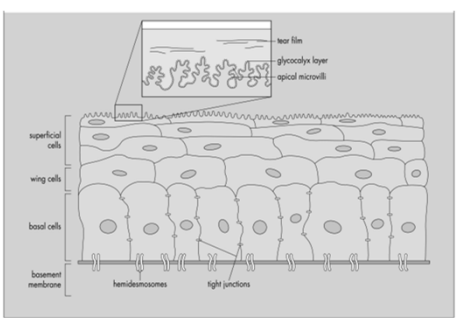


Figure 3.4

3

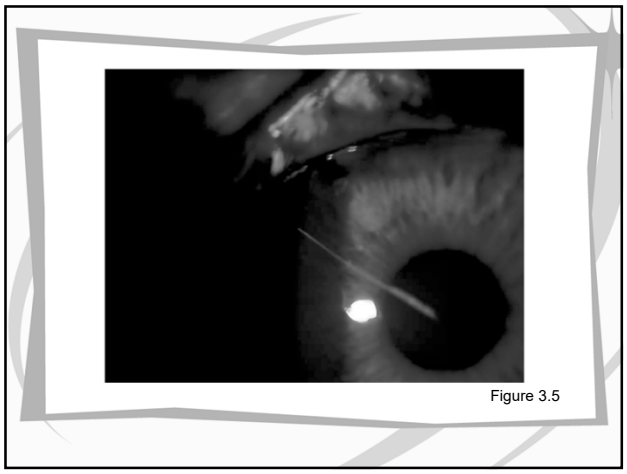
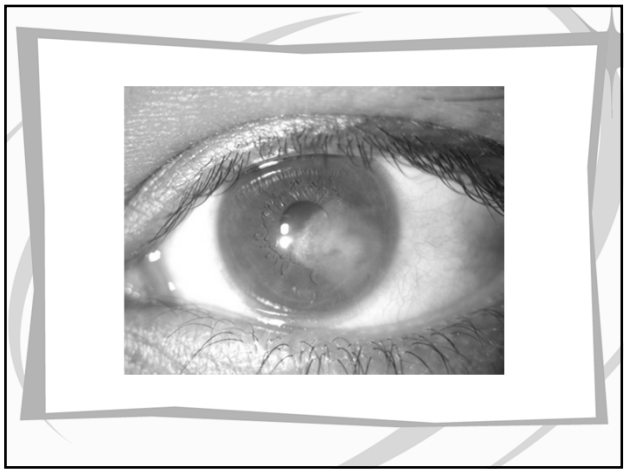


Figure 3.5

4



5

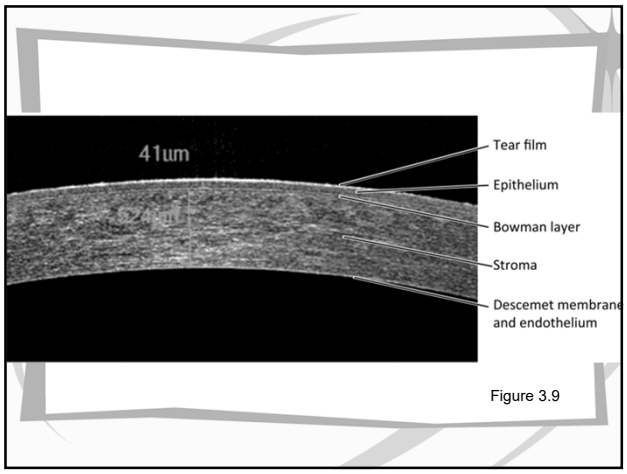


Figure 3.9

6



Figure 3.20

7

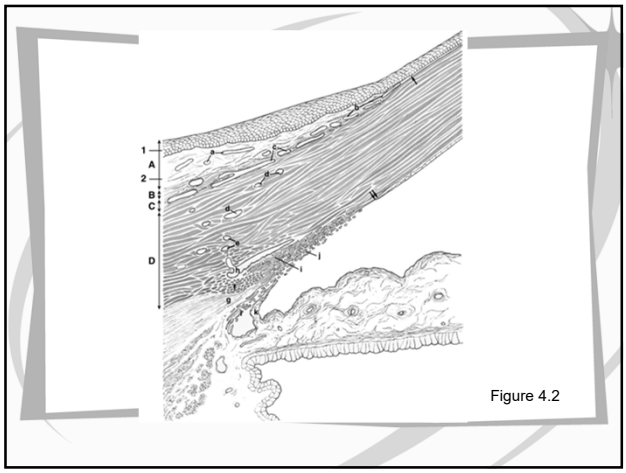


Figure 4.2

8



Figure 4.3

9